

Hair

- Anatomy of Hair	1	- Androgenic Alopecia	24	- Trichonhexis invaginata	40
- Pigmentary unit of Hair	2	- Trichotillomania	29	- pili bifurcati	
- Cycle, Types of Hair		- Alopecia areata	31	- pili annulati	
- Hypertrichosis	5	- Alopecia in LE	37	- pseudomonilethrix	
- Hirsutism	6	- Syphilitic Alopecia		- monilethrix	
- Alopecia	15	- Drug induced		- Bubble Hair	41
↳ Investigations	16	- Abnormalities of Hair shaft	39	- Uncombable hair syndrome	
↳ Trichogram	17	- Trichonhexis Nodosa	39	- plica neuropathica	
- Cicatricial Alopecia	20	- Trichoschisis		- pili torti	42
- Tractional Alopecia	21	- Trichoclasia		- woolly Hair	
- Telogen effluvium	22	- Trichoptilosis		- Loose anagen hair Syndrome	
- Anagen effluvium	23				

Amylee

• Anatomy of Hair:

① The all Cutaneous Surface → populated by Hair Follicles → except



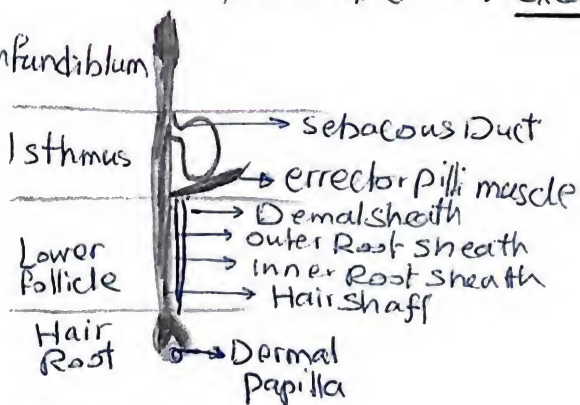

→ palms
→ soles
→ dorsal terminal phalanges of digits
→ glans penis
→ muscutaneous Functions

② Structure: lies

① Infundibulum • lies Above the entry of Sebaceous Duct — • merges & the surrounding surface epidermis

② Isthmus • lies : in between the point of entry of seb. Duct and point of attachment of arrector pili muscle.

③ The Lower Segment:

• From: The point of attachment of arrector pili muscle to → Base of follicle

• Divided to: → Suprabulbar (stem)

→ bulb ends at Adamson's fringe; where cells of future hair loss their nuclei and begin to cornify

• Components of Follicular bulb:

From out → in:

Outer Root sheath
packages - guides the hair shaft; it cornifies

- Hair shaft:

medulla

cortex

Cuticle



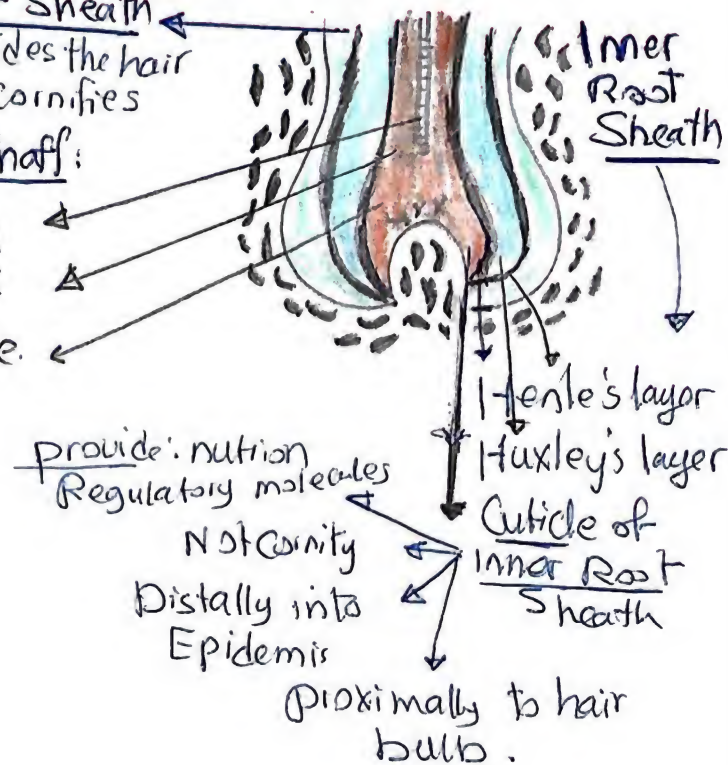

①

Pigmentary unit of Hair Follicle:

* Melanocytes → Differ from those of Epidermis:

- Display longer dendrites
- Lower melanocyte : Keratinocyte (1:1 - 1:4)
- UVB light Not of major regulatory importance
- Hair follicle melanocytes → above and around the upper 1/3 of Dermal papilla
- Transfer - eu - pheo - melanosome → to Differentiating hair follicle Keratinocytes in the pre cortical matrix
- Regenerate from melanocyte stem cells in Hair germ During anagen.
- Hair shaft pigmentation:
 - ↳ Dark hair → Predominance of Eumelanin
 - ↳ Blond / Red Hair → Pheomelanin

Types of Hair:

- ① Lanugo: Fine - soft - unmedullated unpigmented Hair → Covering the fetus prenatally
- ② Vellus: Fine - soft - unmedullated Hair covering most of Youngsters

[2]

③ Terminal: Long - coarse - medullated - pigmented Hair in Adults: eyebrows eyelashes scalp - beard - axilla

* with the onset of puberty → prepubertal Vellus Hairs → Become → Terminal Hairs

* During life time → hair follicle may generate all three types of hair

* A Hair follicle in the scalp → initially produce → Lanugo hair later → terminal hair finally → Balding states it produces Vellus Hair

Hair Cycle:

- D.F.: Autonomus - rhythmic → Transformation of → Fully Developed hair follicles → Through phases of
 - ↳ Regression
 - ↳ growth
 - ↳ Resting

Hair Cycle clock

The autonomus molecular oscillator system that → dictates hair follicle cycling around follicle.

• in the Hair Cycle: 4 stages:

① Active (Anagen) stage.

② Involuting (Catagen) stage:

- Involution of Lower 2/3 of hair follicle.
By massive Keratinocyte apoptosis

③ Resting (Telogen) stage:

new Hairs starting to regrow.

④ Exogen:

- Active hair shaft shedding

* in human scalp → anagen stage →
takes 3 yrs

Catagen stage → 3 weeks

Telogen → 3 months

* Average of scalp growth = 0.35 mm / day.

* The effect of testosterone (T) on hair growth is mediated by: its more potent metabolite: 5 α dihydrotestosterone (DHT)

T → DHT (By) \rightarrow 5 α Reductase
(2 isoforms) \rightarrow Type I
Type II

- Type I: sebaceous glands + liver

* Type II:-

Scalp - Beard.
Chest Hair follicles
Liver - prostate

* DHT \rightarrow 5 α Reductase activity \rightarrow
 $\uparrow \uparrow$ in Bald skin

* DHT \rightarrow temporal scalp Hair Recession
 \rightarrow Development of terminal Hair on
Beard, external ears, Nostrils, Nipples

* Scalp: \rightarrow contain 100,000 hair follicles.
 \rightarrow each hair grows for 1000 days.
 \rightarrow Losses: 100 hair / day.
 \rightarrow Hair grows Rate: 10 mm / month.

* Androgen dependant Hair:

- growth of Facial, trunk, extremity Hair (male)

(- pubic - axillary \rightarrow (Both sex)

\rightarrow clearly dependent on: Androgen
from testicular, adrenocortical, ovarian
sources in Both sex

- Transformation of ~~T~~ T \rightarrow DHT
By 5 α Reductase: at androgen Target cells

[3]

Basic data of human hair follicles	
Total number	~ 5 000 000 (mostly vellus).
Hair cycle distribution (terminal scalp hair)	<ul style="list-style-type: none"> • Anagen: 85-90% • Telogen: 10-15% • Catagen: <1%
Duration of hair cycle phases	<ul style="list-style-type: none"> • Anagen: 2-6 years • Catagen: 2-3 weeks • Telogen: 3 months <p>} <i>Terminal scalp hair</i></p> <ul style="list-style-type: none"> • There are substantial variations in anagen duration: <ul style="list-style-type: none"> ◦ Terminal moustache: 4-14 weeks. ◦ Terminal arms: 6-12 weeks. ◦ Terminal legs: 19-26 weeks. ◦ Vellus: 6-12 weeks. • Premature anagen induction is induced by plucking of telogen hair shafts (depilation). • Estrogens prolong anagen. • Thyroxine promotes growth, corticosteroids retard anagen onset.
Number of lifetime cycles per scalp follicle	10-20
Hair shaft production rate (scalp)	<ul style="list-style-type: none"> • ~ 0.35 mm/day, 1 cm/month. • Hair production is not influenced by cutting/shaving. • Estrogens reduce hair growth rate. • Androgens increase hair growth rate & hair diameter in androgen-dependent sites (e.g. beard).

Trichology terms

Hair bulb	Lowermost portion of the hair follicle.
Hair matrix	Rapidly proliferating keratinocytes that terminally differentiate to produce the hair shaft.
Club hair	Fully keratinized proximal tip of hair shaft, formed during late catagen and telogen; brush-like appearance; characteristic for telogen follicles.
Miniaturization	Terminal-to-vellus hair conversion (e.g. on the balding scalp during androgenetic alopecia); these miniaturized follicles still display an arrector pili muscle.
Arrector pili muscle	Inserts at the level of the bulge; pulls up hair ('goose bumps').
Bulge	Segment of the ORS, located at the level of arrector pili muscle insertion; major seat of epithelial stem cells of the hair follicle.
Secondary hair germ	Additional seat of epithelial and also of melanocyte stem cells; located between club hair and dermal papilla in telogen hair follicle.
Connective tissue sheath (CTS)	Special mesenchymal follicular sheath that is tightly attached to the hair follicle basement membrane and is continuous with the follicular dermal papilla.
Follicular dermal papilla (DP)	Onion-shaped, closely packed, specialized fibroblast population with inductive and morphogenic properties; hair cycle-dependent fibroblast trafficking occurs between CTS and DP; volume of DP determines size of hair bulb and, thus, hair shaft diameter.
Hair patterns	<ul style="list-style-type: none"> • Pubic hair: Horizontal (90% of women, 20% of men), acuminate (10% of women, 50% of men). • Diffuse chest hair: Normally grows only in men, after puberty (until 6th decade). • Axillary: Appears about 2 years after first pubic hairs, sparser in Asians than Caucasians; frequently absent in older individuals. • Trichoglyphics: Single, clockwise parietal whirl present in 95% of individuals.

☀ Hypertrichosis ☀

- D.F: ↑↑ Hair growth in Body of non-androgen-dependant Hair
 - e' Normal androgen metabolism.

[1] Generalized:

(*) Hypertrichosis lanuginosa:

↓ Congenital AR

- The fetal lanugo hairs Not Replaced By vellous or terminal Hair
- Persist, grow excessively, cover whole Body

↓ Acquired

- Fine lanugo Hair grows over large area of Body Replacing normal skin hair.
- its "Paraneoplastic" Syndrome
- associated malignant: GIT, Bronchus, Bladder

(*) pigmented/Terminal Hair Hypertrichosis

[5]

- Congenital
- Prepubertal
- Drug-induced

↓ Congenital

- Generalized.
- ± involve: ~~Ex~~
- gingival Hyperplasia
- Facial dysmorphism
- Skeletal defect
- mental Retardation
- other Congenital Anomalies.

• Maternal

Ingestion of

- Minoxidil
- Diazoxide

↓ Prepubertal

- Involve: Face, forehead, temples, preauricular area, proximal extremities
- Back: hair is "Inverted Fire Tree" Pattern.

↓ Drug induced

- hydantoin
- Diazoxide.
- minoxidil
- Streptomycin
- penicillamine
- Psoralen (PUVA)

- Bushy eyebrows
- Low anterior hairline
- DD: Hirsutism
- mild elevation of Total, free: Testosterone

[2] Localized:

1- (*) Congenital Localized Hypertrichosis:

- 1- HAMATOMAS: melanocytic nevi, plexiform neurofibroma
- 2- Nevoid hypertrichosis: circumscribed developmental defect
- 3- Faun Tail: circumscribed in sacral area. "spina bifida"

2. * Hereditary Hypertrichosis:

- affecting specific anatomic sites:
 - Cubiti → hairy elbow syndrome
 - hairy palm. Soles of acuride
 - Hypertrichosis of the eyebrows

3. * Localized Hypertrichosis

- in hereditary + acquired systemic disease
- e.g: Hypertrichosis in Sun-exposed area is one of signs of porphyria.
 - "porphyria. Cutanea tarda"
 - "Congenital erythropoietic porphyria"

4. * Acquired Circumscribed Hypertri

- After Trauma
- e.g: occupational or surgical wounds
- After inflammation.
- after long term. Local application of glucocorticoids

Hirsutism

1- Def: excessive growth of coarse terminal hair in women on androgen-dependent areas of Body.
e.g: upper lip - Chin - cheeks - chest - Lower abd.
inner aspect of Thighs.

2. Classification:

- I) Constitutional or dermatologic
- II) Endocrine organ Based :
 - Adrenal
 - Ovarian
 - Pituitary
- III) D.t Ectopic Hormone Production
- IV) Iatrogenic
- V) Hepatic
- VI) D.t peripheral failure of converting androgens into Estrogens

3- Epidemiology:

affect 5% of women of reproductive age in The general population

I Constitutional:

Type	Circulating Hormone	Clinical
1- <u>Familial</u>	- Normal value ($\uparrow\uparrow$ end-organ Response to Normal plasma level of Androgens)	- Generalized Facial - Prolongation of preauricular Hair - No other alterations of the SALT syndrome -
2- <u>Adrenal</u> persistent Adrenarch Syndrome Adrenal SAHA \$	- Mild $\uparrow\uparrow$ in DHEA-S	- Thin young women - Feel "stressed" - Central Hirsutism (ant. neck, upper pubic area) - Intense Seborrhea - Nodulocystic Acne - FAGA-11 - oligomenorrhea
3- <u>Ovarian</u> - excess ovarian androgen release - Ovarian SAHA \$	- mild $\uparrow\uparrow$ in free testosterone (DHEA-S normal)	- Young women, Obese - Lateral facial and mammary Hirsutism - Intense Seborrhea - Papulopustular Acne - FAGA-1 - normal menses - Polyomenorrhea
4- <u>Hyperprolactinemic</u> SAHA \$ e Hyperprolactinemia	- slight $\uparrow\uparrow$ in prolactin	- Central - lateral hirsutism - Sometime \rightarrow Seborrhea \rightarrow Acne \rightarrow FAGA-1 \rightarrow Oligomenorrhea galactorrhea

II Endocrine Based-organ

① Adrenal : $\begin{cases} \rightarrow \text{Non-Tumoral} \\ \rightarrow \text{Tumoral} \end{cases}$

A) Non-Tumoral



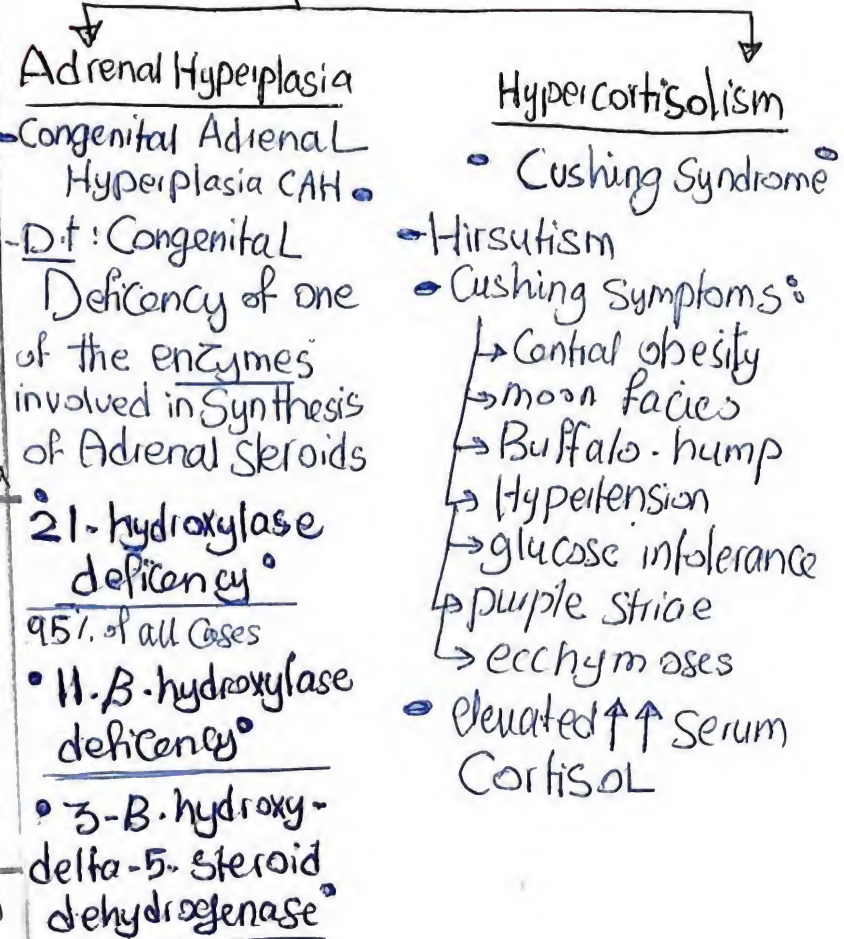

B) Tumoral adrenal Hirsutism: Virilizing adrenal adenoma - Carcinoma

② Ovarian

A) Non-Tumoral:

PCO

- polycystic ovary syndrome

- After Normal menarche

↓
Develop: persistent
Oligo or Amenorrhea.

accompanied by:
Infertility

- Acne → 70% & ptn
- Hirsutism → 90%

Hyperthecosis

= PCO But e⁻
Greater production
of Androgens
(Testosterone)

- ptn e⁻ signs
of
- Virilization
- Hirsutism

- Androgenic
Alopecia

B) Tumoral:

- mild relative to the degree
of virilization in older
- specially post menopausal
women

③ Pituitary ↑↑

→ ACTH
(Cushing's disease)
→ Prolactin

Congenital adrenal hyperplasia

Classic CAH:

- During the first 2 weeks of life: dehydration and electrolyte abnormalities (due to cortisol deficiency); ambiguous genitalia in female neonates, hyperpigmentation of the genitals, flexural areas & palmoplantar creases.
- Precocious pubarche, followed by hirsutism, acne and patterned alopecia.
- Lack of breast development in women and a large penis with small testicles and no spermatogenesis in men

Late-onset (non-classic) CAH:

- Occurs due to partial deficiency of one or more enzymes in the metabolic pathway leading to cortisol production.
 - It usually becomes apparent during adolescence or young adulthood.
 - Unlike classic CAH, late-onset forms may have manifestations that are subtle and easily overlooked. Women with late-onset CAH may have normal menstrual cycles and normal basal serum hormone levels.
 - Stimulation of the adrenal cortex with ACTH is necessary to detect the enzymatic defect. About 80% of the patients will present with polycystic ovary syndrome (PCOS).
- Cryptic CAH:** Described in family members of patients with CAH:
- Same biochemical alterations as the affected individuals.
 - No clinical manifestations.

* Hirsutism of Adrenal origin:

1. Central Hirsutism
(ant. neck to upper pubic)
2. Female androgenetic
Alopecia
(FAG A, Ludwig I-III)
or male pattern
Androgenetic alopecia
3. Signs of virilization
4. Thin

* Hirsutism of Ovarian origin:

1. Lateral
(on neck, Breast)
2. FAG A I-II
3. Menstrual
Disorders
4. Obese

III D.t Ectopic hormone Production:

- Ectopic **ACTH** secretion By:
 - lung Carcinomas
 - Carcinoids
- production of **B-HCG** By: Choriocarcinoma.

IV Iatrogenic hirsutism:

- Due to: Anabolic **steroids** Administrate to women
- once steroid Discontinued \rightarrow Hirsutism improves

V Hepatic Hirsutism:

- With Liver Disease: \downarrow in Sex Hormone - Binding globulin (SHBG).
- more Free Testosterone \rightarrow Conversion to DHT

VI D.t peripheral failure in Converting Androgen into Estrogen: $\uparrow\uparrow\uparrow$ Free Testosterone.

* HAIR - A'N Syndrome:

HyperAndrogenism. Insulin Resistance, Acanthosis Nigricans

4* DD:

Defeminization	Virilization
<ul style="list-style-type: none"> - Acne - Female androgenic Alopecia (CFAGA) - Menstrual alteration (Oligo) - Breast atrophy - Loss female Body contours - Rugosity of vaginal column $\downarrow\downarrow$ - Infertility 	<ul style="list-style-type: none"> - Hirsutism - Female androgenic Alopecia of male pattern (CFAGAM) - Amenorrhea - Muscle mass $\uparrow\uparrow$ - Clitromegaly - Coarsening of Voice

5 - Evaluation of ptn:

1-History 2-examination 3-Lab invest

- ① History :-
- Age of onset
 - rate of progression
 - medication
 - Virilization Symptoms
 - menstrual
 - Family
 - pregnancy
- \rightarrow if History of: Rapid progression, Sudden onset of Hirsutism and virilization \rightarrow Neoplastic Source.

② Examination:

1- Degree of hirsutism By:

↳ Ferriman, Gallwey Scoring System

2- Signs of virilism:

↳ Acne ↳ Frontal balding
↳ Clitoromegaly
↳ ↑↑ muscle mass

3- if suspect Tumor of ovarian or adrenal, origin:

↳ Sonography ↳ CT
↳ MRI of abd, pelvis.

③ Laboratory Evaluation:

↳ Determine of Serum level of

A Testosterone • DHEA-S • FSH • LH
17-hydroxyprogesterone • prolactin;

1- Serum total Testosterone $> 200 \rightarrow$
↳ androgen-producing Tumor

2- marked elevation DHEA-S $> 700 \rightarrow$
↳ adrenal Tumor

3- phé PCO • modest elevation in testosterone and DHEA-S.

• elevated level of LH • normal or Low FSH

4-
$$\text{LH/FSH Ratio} > 3:1$$

$$\text{Free Androgen index (FAI)} = \frac{\text{Total T (nmol/L)}}{\text{SHBG (nmol/L)}} \times 100$$

↳ normal value = 7-10

↳ more useful in: mild-moderate hirsutism =
Diagnosis of mild androgen excess as a Cause

5- Elevation in Basal plasma level of 17-hydroxy-Progesterone = CAH

- Lower level $< 200 \text{ ng/dl} \rightarrow$ exclude the disease

- mild elevated 300-1000 \rightarrow Require ACTH stimulation Test

B ACTH stimulation Test:

• 250 $\mu\text{g} \rightarrow$ IV. of ACTH

• level of 17-hydroxyprogesterone measured Before and 1hr After The injection.

• post stimulation values exceed $> 1000 \rightarrow$ indicate +ve test result.

- C** 3 α -androsterone diol glucuronide:
 (3 α -Adiol Gi) its DHT metabolite
 - good indicator of: peripheral androgen action
 - its concentration has No correlation w/ Degree of Facial hirsutism, doesn't provide any info
 - Androstenedione glucuronide \rightarrow Reflect peripheral androgen action Better than 3-Adiol

- D** Dexamethasone Suppression test:
 - (1.5 - 2 mg daily by mouth for 5-7 days)
 - The pattern of Response of plasma Free Testosterone, DHEA-S, Cortisol \rightarrow Segregates pt's diagnostically

6 - Treatment:

1 Cosmetic methods:

- \rightarrow Hair bleaching \leftarrow 6% hydrogen peroxide or 20% ammonia solution
- \rightarrow Shaving-depilation \leftarrow tweezers, wax, chemicals
- \rightarrow Electrolysis
- \rightarrow Laser (Alexandrite, Nd YAG, diode)

2 ttt of neoplastic causes of Hyperandrogenism:

- (Androgen-Secreting tumors - Cushing's)
 \rightarrow Surgery \rightarrow X-irradiation \rightarrow chemotherapy

3 ttt of Non-Neoplastic causes of Hyperandrogenism = Antiandrogens uses

- \rightarrow in women: Acne, Hirsutism, AGA
- Androgenic alopecia
- Hidradenitis suppurative
- Premenstrual Syndrome
- Fox-Fordyce disease
- prostate Carcinoma
- Acne vulgaris
- Hirsutism
- Seborrhea
- Precocious puberty

1 Suppression of Adrenal androgen

- 1- Dexamethasone 0.25-0.5 mg/d in evening \rightarrow for 3 months (H of choice)
- 2- prednisone 7.5 mg/d \rightarrow for 2 months
 Then Reduce to 5 mg/d \rightarrow for 2 months
 Then Reduce to 2.5 mg/d \rightarrow until 6 months (Alternative Regimen)
- 3- Deflazacort: initial Dose 30 mg/d \rightarrow 1 month
 maintenance dose: 6 mg/d \rightarrow upto 2 yrs

② Suppression of Ovarian androgens:

1- By oral contraceptives OCP:

Containing \swarrow estrogen
ethinyl estradiol
Progesteron-

- Its 1st line ttt in Hyperandrogenic women desiring Contraception

- Ethinyl estradiol \rightarrow stimulate the production of SHBG.

2- Gonadotropin-releasing Hormone (GHRH) agonist: Leuprolide acetate

Dose: 3.75 mg/every 28 days
for 6 consecutive months

Suppress pituitary and gonadal function \rightarrow Through Reduction in LH, FSH levels

3- Triptorelin (another GHRH agonist) as a therapy of SAHA ovarian &

③ Suppression of pituitary gonadotropin release:

By gonadotropin-releasing hormone agonists:
e.g. Leuprolide acetate, Nafarelin

④ Androgen Receptor Blockades:

a) Spirolactone "Aldactone" aldosterone antagonist

- with mild antiandrogen activity

- Dose: 50 - 200 mg/day \rightarrow for 6 months
in women $\hat{=}$ limited disease: e.g. acne only or AGA only

- Drospirenone

= 17- α -Spirolactone derivative with:
progestic, antiandrogenic, antialdosterone like

Dose: 3 mg/day During the 21-day cycle
along $\hat{=}$ 30 μ g of ethinyl estradiol \rightarrow Option for the ttt of: SAHA

- Drospirenone doesn't cause weight gain

b) Cimetidine (Tagamet):

Histamine H₂ antagonist 300 mg 5 times/day

c) Cyproterone acetate (CA) Androcur

- Synthetic steroid derivative of 17-hydroxy progesterone.
- It Blocks the Binding of DHT to androgen receptors at the androgen target sites. such as Hair follicle.
- It inhibit gonadotropins Secretion
- Long term therapy \rightarrow associated $\hat{=}$ Reduction in Cutaneous 5- α Reductase activity
- Dose: 20 mg - 100 mg daily from Day 1 to Day 10 of the Cycle
- Contraception indicated During Ht D.t possibility of antiandrogen effect on Developing fetus

d) Flutamide 125 - 500 mg/d.

- potent, nonsteroidal, Selective Anti-androgen \rightarrow Block androgen receptor
- used $\hat{=}$ Contraceptive
- Risk of hepatotoxicity

[13]



5 5- α -reductase inhibitor:

"Finasteride" proscar

- Dose: 5 mg/day in AGA
- it inhibit α -reductase inhibitor
- "Dutasteride" = more potent reductase inhibitor Than Finasteride.
- inhibit Both types I and II 5 α -reductase



6 Ketoconazole "Nizoral":

- it inhibits Steroid production
- Dose: 400 - 1200 mg/day

4 Suppression of pituitary prolactin production:

- Bromocriptine = 2.5 - 7.5 mg/day
- Cabergoline = only once weekly



5 Metformin (Glucophage):

- 500 - 850 mg
- used in Ht of Hirsutism associated $\hat{=}$ Hyperinsulinemia
- may be part of PCOs
- Dose: initial Dose = 500 mg $\hat{=}$ Breakfast for 1 week then 500 mg $\hat{=}$ Breakfast + Dinner for 1 wk then 1.5 mg daily in 2-3 divided doses.

Metformin

- Biguanide used in ttt of type II DM

- Action:

↳ ↓↓ the hepatic glucose output

↳ ↑↑ glucose utilization by muscles + adipocytes.

↳ as a Result of improvement in glycemic control → Serum insulin Concentration decline slightly

↓
Thus improving Hyperinsulinemia and its signs

↳ platelet anti aggregating effect

↳ Anti oxidant effect

- Use:

- Hirsutism - Acne

- Hidradenitis suppurativa

- Acanthosis nigricans

- Psoriasis

- Side effect:

- Leukocytoclastic vasculitis

- Bullous pemphigoid

- Psoriasisiform Drug eruption

- lichen planus

6 Topical therapy : • Spironolactone or its metabolite Canrenone (1-3%)

• Topical eflornithine (Vaniqa) 15%.

7 Surgical Therapy : For Ovarian - adrenal tumors

8 Iatrogenic hirsutism : Responsible Drug must eliminated



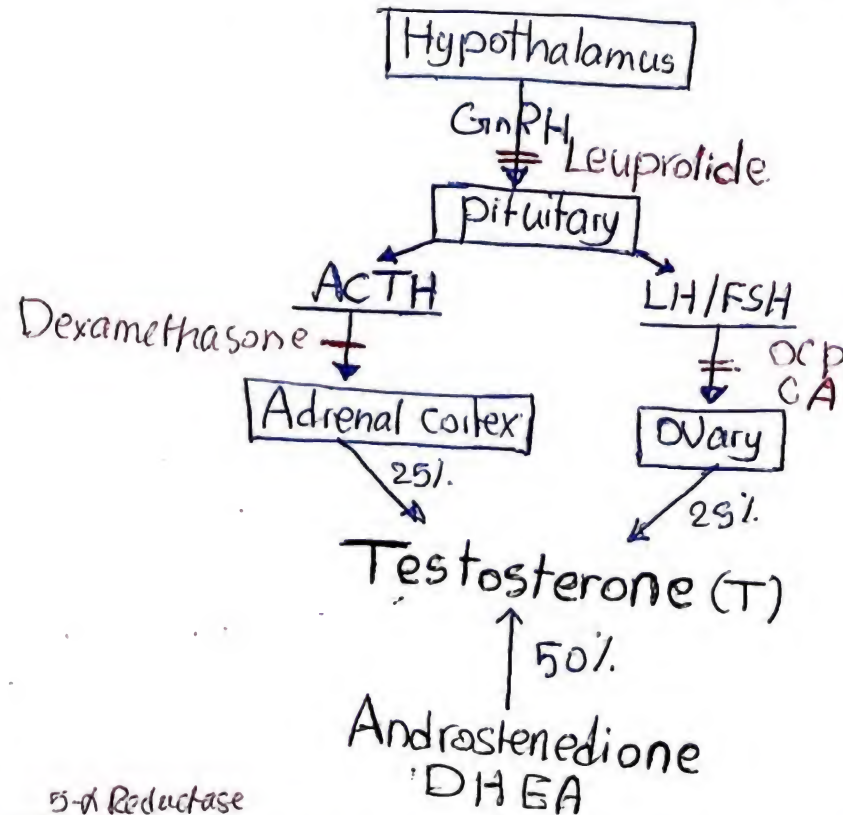

5- α Reductase
 T $\xrightarrow{\text{Finasterid CA Androgen target Cell}}$ DHT $\xrightarrow{\text{CA Flutamide Spironolactone}}$ DHT + Androgen Receptor
 * site-specific Blockage by different Drugs

Differential diagnosis of hirsutism

History & physical examination

Evaluate for symptoms & signs of:
Cushing's syndrome, acromegaly, menstrual alterations, virilization
Review medications, including supplements

Testosterone

(nl = 20-90 ng/dl)

Normal or slightly >100 ng/dl

SHBG ↓
3aAG normal/↑
Free testosterone slightly ↑

Constitutional hirsutism

Ovarian

Adrenal

Familial

Hyper-prolactinemia

DHEA-S nl
Δ4A nl/↑

DHEA-S ↑
Cortisol ↑*

Normal analysis

Prolactin ↑

17-OH
Δ4A
3aAG

17-OH-progesterone
Δ4-Andostenedione
3α-androstanediol glucuronide

* If clinical picture is very intense.
SHBG = steroid hormone-binding globulin.
DHEA-S = dehydroepiandrosterone sulfate
CAH = congenital adrenal hyperplasia

Testosterone levels 100-200 ng/dl

Free testosterone greater (proportionally)
DHEA-S normal
SHBG ↓
FSH ↓, LH ↑
Estrone ↑↑
Prolactin slightly ↑
Pelvic ultrasound

Polycystic ovary syndrome

DHEA-S & Δ4A moderately ↑

CAH

Cushing's syndrome

Cortisol nl
17-OH ↑

Cortisol nl
17-OH nl/↑

Dexamethasone suppression test
ACTH stimulation test
CT scan, venous catheterization, etc.

Testosterone levels >200 ng/dl

CT scan or ultrasound of adrenal glands & ovaries

Adrenal tumor

Ovarian tumor

Cortisol nl/↑
17-OH nl/↑
DHEA-S ↑↑↑
Rapid symptoms

DHEA-S nl
3aAG ↑

☀ Alopecia ☀

- D.F: loss of Hair from normally Hairy Regions of the Body = Hair Fall. (2) Examination:

- Evaluation of ptn & hair loss:

① History: (shedding - Thinning)

- | | |
|---|---|
| <p><u>shedding</u></p> <ul style="list-style-type: none"> - Lots of Hair coming out each Day - Over short period (1-2 mths) - e.g: telogen effluvium
anagen effluvium
alopecia totalis | <p><u>thinning</u></p> <ul style="list-style-type: none"> - more scalp visible - less hair than before - But without noticeable Hair Fall - e.g: Androgenic
Senile Alopecia |
|---|---|

• Duration: < congenital (since Birth)
Aquired.

• Family History: in hair-shaft disorders and Androgenic alopecia

• other: Grooming practices - Hair Dye
Bleaching

② pattern of Hair Loss:

- | | |
|---|---|
| <p><u>patterned</u>
or
<u>Circumscribed</u></p> <p>area of Alopecia confined to → one or several portions of scalp</p> <p>↓</p> <p>leaving at least a portion of scalp <u>uninvolved</u></p> <p>e.g: patchy alopecia areata</p> | <p><u>Diffuse</u></p> <p>- uniform Reduction in Hair Density over all portions of the scalp</p> <p>e.g: telogen effluvium</p> |
|---|---|

③ Hair Fragility associated & some Hair-Shaft Disorders: e.g: Trichorrhexis nodosa

④ The scalp surface:

- to detect inflammatory form of alopecia or scarring alopecia
 - e.g: psoriasis - or histiocytosis of scalp
- Can Cause: Dramatic Scalp Disease.

③ Investigative techniques:

*a) Gentle hair pull test:

- 50-60 hairs are grasped firmly Between the thumb and forefinger
- Firm steady traction is applied
- Normally: <10% of pulled sample Can Be extracted with single pull.
- ↑↑ amount of Telogen hairs → telogen effluvium
- presence of dystrophic anagen Root → Diagnostic & Anagen effluvium
- The ptn should not wash her hair with shampoo at least **24 hr** Before the Test.
- The pull test is Normally -ve on the day of shampooing

*b) Forcible Hair pluck test:

(Trichogram)
(Hair root status)

16

- The proportion of anagen to telogen follicles in the Scalp → determined from plucked Hairs at a given point.

- A Bundle of 50-60 Hairs → pulled out all together
By: Rapid tug with artery Forceps



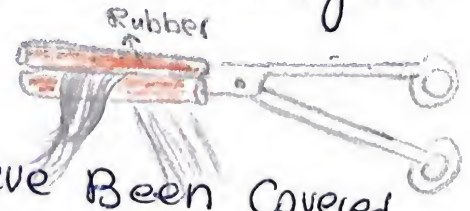

- The gripping parts of which have Been Covered with rubber.
- The hair must Not washed for **5-7 days** Before.
- The Hair is put immediately into petri-dish → Containing dampened cotton
- The Hair Root → placed Between two slides in a solution of physiological Saline → examined under X10-30 microscope



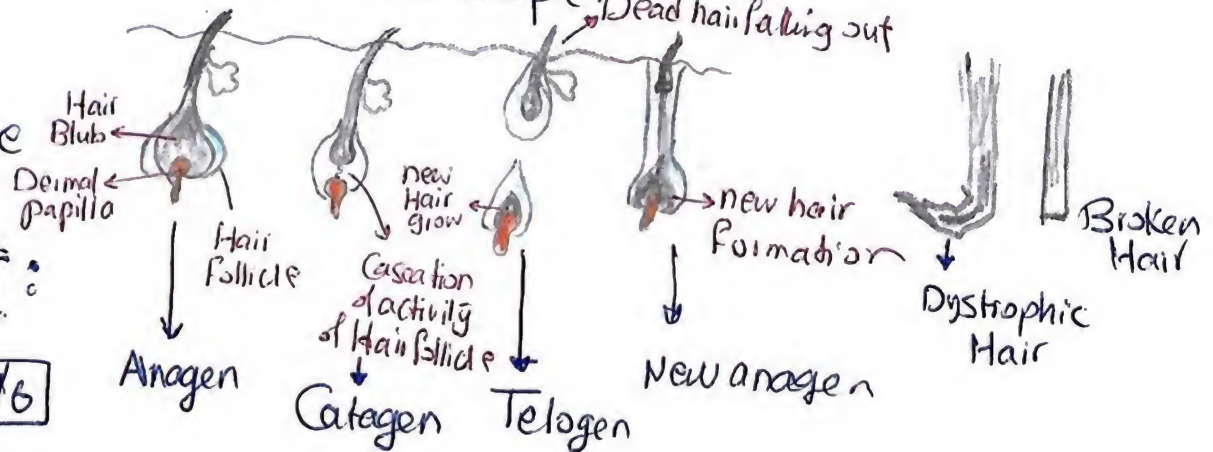

The principle features of Trichogram

↳ Anagen hairs: The Root: Largest at Base. equal Diameter throughout.

- The inner root sheath → present, firm.

↳ Telogen hairs: Root: Club-shaped.

- Lack of angulation.
- Loose sheath.

↳ Dystrophic hairs:

- Occur in: pathological conditions.
- Thin - without Root sheath, taper at proximal end and Break off here.

* Normal Trichogram:

- Normally → 85% of the roughly 100,000 hairs on scalp → in Anagen stage

→ 0.5 - 1% in Catagen stage.

→ 15% in Telogen stage.

- Normally → 25 - 100 telogen hairs lost/day

* Unit area trichogram:

- The test similar to Trichogram in technique
- It gives more information about Hair Follicle Density, proportion of anagen fibers Hair Shaft Diameters.

c) * Trichoscan:

- Its automated software program
- For analysis of Hair growth.
- Images taken from small analyzed area of scalp.
- Transitional area of Hair Loss Between normal Hair and Balding Region Must Chosen.
- Can Be used for: Long term follow-up and quantification

d) * Time shed-hair-count:

- ptn → Collect and count every shed hair over 24 hr (N = 50 - 100/day)
- Scalp hair is Brushed for exactly 1 min → hairs shed is Counted.
- ↳ High value > 150 = active hair loss
Higher number or Lower = worsening or Resolution

e) * Global Photography:

- Images of vertex-frontal-temporal region
- Used as standard to follow up and Detect clinical changes happen.

(F)* Hair growth window :

- to assess the rate of hair growth in ptn complain that their hair doesn't grow at all.
- Small patch of scalp (2x2 cm) → shaved.
- After 1 week → the hair in this area should be 2.5 mm in Length.
- in ptn e: trichotilomania, Occlusion of The window may be necessary to prevent Trauma of this area.

(G)* Scalp Biopsy :

- Detect presence of Inflammation and scarring
- For histopathological evaluation of Cases of Hair Loss → two 4mm punch Biopsy are taken from Scalp
- They should be deep enough to reach The Subcutaneous fat as The bulbs of anagen follicle → at this depth
- Specimen → vertically and other horizontal
 - ↓
examin changes at DEJ and S.C. fat
 - ↓
show all follicles → detect pathological changes

(h)* Dermoscopy :

(1)* Lab investigations :

- No Routinely Recommended investigations
- according to history :
 - Serological test for syphilis
 - Direct KOH, Culture in T. Copitis

* Results of Hair pull test and pluck test in different Types of Alopecia ^{25 Jan}

Results of hair pull test and hair pluck test in different types of alopecias

	Hair pull test	Hair pluck test
Alopecia areata	Positive at edges of expanding circumscribed patch or diffuse in wide-spread disease; some dystrophic anagen as well as telogen hairs will be found.	The more active the disease, the higher the telogen count will be (can reach 100%) and the more likely the dystrophic anagen hairs will be present.
Androgenetic alopecia	Normal	Normal or slightly increased telogen count in affected area.
Telogen effluvium	Increased numbers of normal telogen hairs.	Telogen count elevated in all parts of the scalp; (>20% suspicious; >25% diagnostic); no dystrophic (pencil-point) hairs present.
Trichotillomania	Both hair pull & hair pluck are normal in unaffected areas	
Traction alopecia		
Non-scarring alopecia in SLE	Numerous telogen hairs can be extracted in a telogen effluvium. Both telogen hairs and dystrophic anagen hairs can be extracted in the anagen effluvium pattern.	In a telogen effluvium, normal telogen and anagen hairs are found and the percentage of telogen hairs is increased (> 20%). In an anagen effluvium, both telogen hairs and dystrophic anagen hairs are found; normal anagen hairs are scarce.
Chronic cut. LE	May be positive at the periphery or within involved areas, negative in normal-appearing scalp.	Increased telogen count at periphery or within involved areas, normal elsewhere on scalp.
Pseudo-pelade of Brocq	Reportedly positive for anagen hairs in rare cases of marked disease activity.	Unlikely to be helpful.
Lichen planopilaris	+ve at the periphery or within involved areas, negative in normal-appearing scalp.	Increased telogen count at periphery or within involved areas, normal elsewhere on scalp.
Syphilitic alopecias	Expected to be positive for increased numbers of telogen hairs.	Expected to be positive for an increased telogen count (100% in some cases).

Cicatricial Alopecia

↔ as a Result of:

Destruction of hair follicles By Scar tissue Formed in Scalp.
Leading to: irreversible alopecia



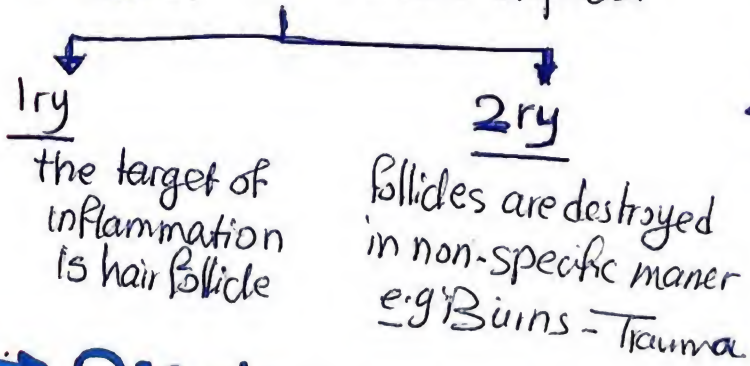

→ Pseudopelade of Brocq:

- affect: women more 30-55yr
- Slowly - chronic - progressive irregular defined - confluent patches of alopecia
- affecting mainly: the Crown or the Back of the head.
- in Early stage → patches show mild perifollicular Erythema.
- Late stage → smooth, shiny atrophy without inflammation

- with absence of follicular pores
- Few solitary hairs → persist within the atrophic patches

↔ Causes:

① Congenital or developmental defect:

- Aplastic Cutis
- epidermal nevi
- Incontinentia pigmenti
- Ichthyosis
- Focal dermal hypoplasia
- Poro Keratosis
- Darier's Disease
- epidermolysis Bullosa

② Physical injuries:

- mechanical Trauma, Burns, Radiodermatitis

③ Infections:

- Fungal: Kerion - Favus
- Bacterial: LV - gumma - leprosy - Carbuncle
- Viral: HZ - Varicella

④ Tumor:

BCC - SCC - Cylindromas

⑤ CTC

⑥ Collagen diseases:

< DLE, morphea

⑦ Dermatosis of unknown etiology

20
pseudoma ganginosum

LP - Graham little S

↔ Histopathology:

- ① moderate perifollicular lymphocytic infiltrate
- ② later: The Epidermis Become thin and atrophic
Dermis: Densely Sclerotic
- ③ Collagen Bundles → vertically to the surface of the skin mark former follicles.

↔ DIF:

- ve or minimal IgM at BMZ

↔ treatment:

- 1- Intra dermal injection of Corticosteroids
- 2- Antimalarials, Anti-inflammatory Drugs

↔ other Common Causes of Scarring Alopecia of pseudopelade Type:

- lichen planopilaris - chronic DLE
- Morphea - Necrobiosis lipoidica.
- Folliculitis decalvans.

29-22


2. ✨ Traction Alopecia ✨

- Biphase form of hair loss
- Initially: The hair loss is temporary → Hair Regrowth occur
- Then: The condition Behaves like a non-cicatricial alopecia
- if excessive traction: maintained for years
→ The hair loss Become permanent (End-Stage or burnt-out)
- There also may be folliculitis

Lichen planopilaris (LPP) (Figs 8, 9)

1) <u>Classic</u>	<u>Women</u> >	Pruritic, multifocal or central alopecic patches with follicular hyperkeratosis & erythema at hair-bearing margin.	May be present.	<ol style="list-style-type: none"> 1. Topical steroid \pm IL-TAC. 2. Oral retinoid, prednisone, HCQ, topical cyclosporine. 3. Oral cyclosporine, griseofulvin. 4. Antiandrogens as finasteride & dutasteride were recently reported to be effective in treatment of frontal fibrosing alopecias*. 5. Pioglitazone** (an antidiabetic agent).
2) Frontal fibrosing alopecia (FFA) (Figs 10-21)	Post-menopausal	Frontotemporal recession often with classic LPP at hair-bearing margin. Eyelash loss, facial papules, and body hair involvement were associated with severe FFA*.	May be present (eyebrow>).	
3) <u>Graham-Little</u> syndrome	<u>Adults</u>	Patches with follicular hyperkeratosis.	May be present (non-scarring in axillary & pubic areas).	

Clinical

Entity	Epidemiology	Scalp	Non-scalp	Therapeutics
Central Centrifugal Cicatricial Alopecia (CCCA) (Hot Comb Alopecia)	Black women > who use caustic hair care products or using "hot combs" Premature desquamation of the inner root sheath.	Central scalp; non-inflamed, flesh-colored symmetric patch.	Absent	1. Cease traumatic / chemical hair care practices. 2. Topical steroid + oral tetracycline.
Alopecia mucinosa 	All ages —	Polymorphous dis, e.g. erythematous plaques with patulous ostia, alopecia areata-like, diffuse or complete alopecia, ... etc.	May be present; rule-out malignancy.	For primary form: 1. Topical steroid, ILTAC. 2. Minocycline, isotretinoin. 3. Phototherapy.
Keratosis follicularis spinulosa decalvans (KFSD)	Onset in childhood Congenital	Patchy, follicular hyperkeratosis ± perifollicular erythema.	Present, photophobia.	1. Topical steroid, ILTAC. 2. Isotretinoin.
II) Neutrophilic				
Folliculitis decalvans	Adults —	Central scalp >, grouped follicular pustules, military abscesses or hair-bearing margin.	Absent	1. Antibiotic ± steroid. 2. Rifampicin + 2 nd antibiotic. 3. Fusidic acid + zinc.
Perifolliculitis capitis abscondens et suffodiens (Dissecting cellulitis)	Black men >	Painful, boggy, contagious dermal alopecic nodules that can spontaneously suppurate, sinus tracts.	Follicular occlusion triad, arthritis	1. Oral isotretinoin, topical isotretinoin + clindamycin. 2. ILTAC, incision & drainage if painful, localized. 3. Antibiotic, zinc. 4. Prednisone, dapsone.
III) Mixed				
Acne keloidalis	Black men >	Occipital scalp, firm red-brown papules, papulopustules, nodules & keloidal plaques.	Absent	1. ILTAC ± antibiotics. 2. Excision (plaque form).
Acne necrotica varioliformis	Adults	Anterior scalp, pruritic, tender umbilicated papules, punched-out crusts, varioliform scars.	May be present (seborrheic areas).	1. Antibiotics ± topical steroids. 2. Isotretinoin, ILTAC.
Erosive pustular dermatosis	Elderly women >	Asymptomatic, crusted purulent plaque.	Absent	1. Topical steroid, calcipotriol. 2. Zinc.

3- ❄️ Telogen effluvium ❄️

- D.F.: Following stress conditions → many Anagen hair follicles enter prematurely into telogen

- Diffuse shedding of Hair occurs 3-4 months after exposure to Stressful event → continue for months
- the prognosis is good → unless stress is repeated.
- Spontaneous Complete Regrowth takes place in 6 months.

• Causes:

⊗ Physiologic:

- physiological effluvium of Newborn
- post partum effluvium

⊗ Injury - Stress:

- | | |
|---|--|
| <ul style="list-style-type: none"> → High Fever → Severe infection → Severe chronic illness → Severe psychological stress | <ul style="list-style-type: none"> → Hypothyroidism → Major Surgery → Endocrinopathy → Drugs: Retinoids, Anticonvulsants, Antithyroids - anticoagulant |
|---|--|

• chronic telogen effluvium: CTE

- Shedding hair for longer than > 6 months

- Etiology:



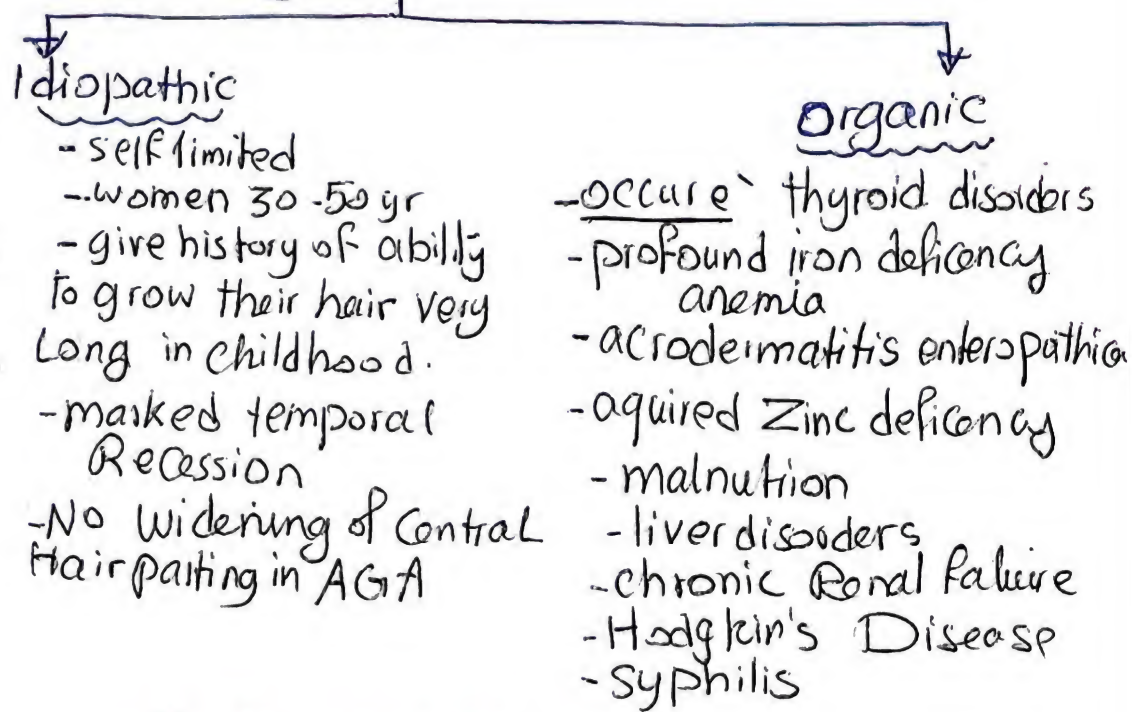

• Lab. evaluation:

- 1 Iron deficiency \leq serum level ferritin 70 or less in liver disease 40 $\mu\text{g/L}$

- Related to: alopecia areata androgenic alopecia telogen effluvium
- Ht & deficiencies

2 Biopsy:

- normal total number of follicle
- ↓ number of terminal anagen hair
- ↑ number of terminal telogen hairs
- normal number of villus hairs
- No peribulbar inflammation

- Pathogenesis: Jap. 17/11

Pathogenesis*

There are 5 types of telogen effluvium based on different phases of the hair cycle:

	Pathology	Occurs in
Immediate anagen release	Follicles enter telogen prematurely.	Acute telogen effluvium (high fever, surgical trauma, sudden starvation, hemorrhage or severe emotional stress) and in chronic organic telogen effluvium.
Delayed anagen release	During pregnancy, hairs remain in prolonged anagen rather than cycling into telogen and postpartum conversion to telogen will result in increased shedding 2-3 months after childbirth.	Postpartum hair loss.
Short anagen syndrome	Shortening of anagen, so club hairs are released 4-6 weeks after the onset of anagen.	AGA and chronic idiopathic telogen effluvium.
Immediate telogen release	Shortening of normal telogen.	Using drugs such as minoxidil.
Delayed telogen release	Occurs after a prolonged telogen followed by transition to anagen.	Occurs seasonally in some humans.

4 ❄️ Anagen effluvium ❄️

• D.f.: Acute - within few days

Extreme alteration of growth of the majority of anagen follicles → Dystrophic (exclamation hairs)

→ fragile - prematurely shed.  Broken Hair
tapering - paler at scalp
shrunken bulb

→ Resulting in: Acute - extensive alopecia

Trichogram: normal % of telogen hairs with reduction of normal anagen hair, Dystrophic Hair

Causes: 1 alopecia areata 2 Drugs → cytotoxic anticancer 3 Radiation therapy

✱ 5- Androgenic Alopecia ✱

- D.f: progressive transformation of Terminal follicles into Vellus follicles
- Induced By: androgenic stimulation of genetically predisposed Hair follicles together w/ Aging role
- AGA → very common condition. Specially white Races. 90-95% of cases

• Pathogenesis:

[1] Genetic determination:

- Autosomal Dominant - inheritance
- polygenic
- Female less likely to have strong family history

[2] Androgen:

- Baldness doesn't develop in males before puberty.
- Develop after testosterone administration

- Only in those who were genetically predisposed
- in some women → even grossly abnormal levels of androgen → Cause No clinically significant Baldness
- all such pts are necessarily hirsute.

[3] Aging:

- There is progressive extension of area of Baldness with aging

* Suspected genes polymorphisms:

- androgen Receptor Gene
- Gene Coding for 5 α -Reductase enzyme.
- Insulin gene
- Aromatase gene

* There is No Rise in androgen in AGA and normal male and female levels of androgens are sufficient to cause the hair loss in those genetically predisposed.

• Changes in hair cycle dynamics:

1. Duration of anagen $\downarrow\downarrow$ in each cycle.
2. Length of telogen \rightarrow Constant or Prolonged
3. Result in \rightarrow Reduction of anagen:telogen Ratio
4. \rightarrow the successive shortening of hair cycle \rightarrow The anagen Duration becomes so short that growing hairs fail to achieve sufficient length to reach the surface of the skin \downarrow Having empty follicular pore.

• Hair follicle miniaturization:

- Androgen targets \rightarrow Dermal papilla leading to \rightarrow follicular miniaturization and hair cycle changes
- Smaller follicles \rightarrow Result in finer hairs \rightarrow followed by \rightarrow Reduction in pigment production



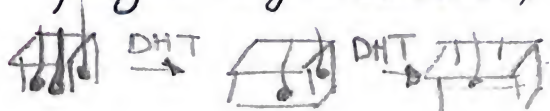

• Diagnosis:

1. Family History + Examination
2. Trichogram - Scalp Biopsy:
 - \rightarrow normal total number of follicles
 - \rightarrow proportion of telogen hairs
 - \rightarrow Reduction in size of affected folliclesResult in: $\downarrow\downarrow$ in Diameter of Hairs produced.
3. Lab test:
 - for androgen excess in female
 - \rightarrow Terminal: vellous Hair Ratio \rightarrow Reduces From 8:1 to $<4:1$
 - \rightarrow Anagen:telogen hair Ratio \rightarrow Reduces From 12:1 to 5:1
 - \rightarrow association Between AGA and CVS Risk Factors was found.

• Clinical Features:



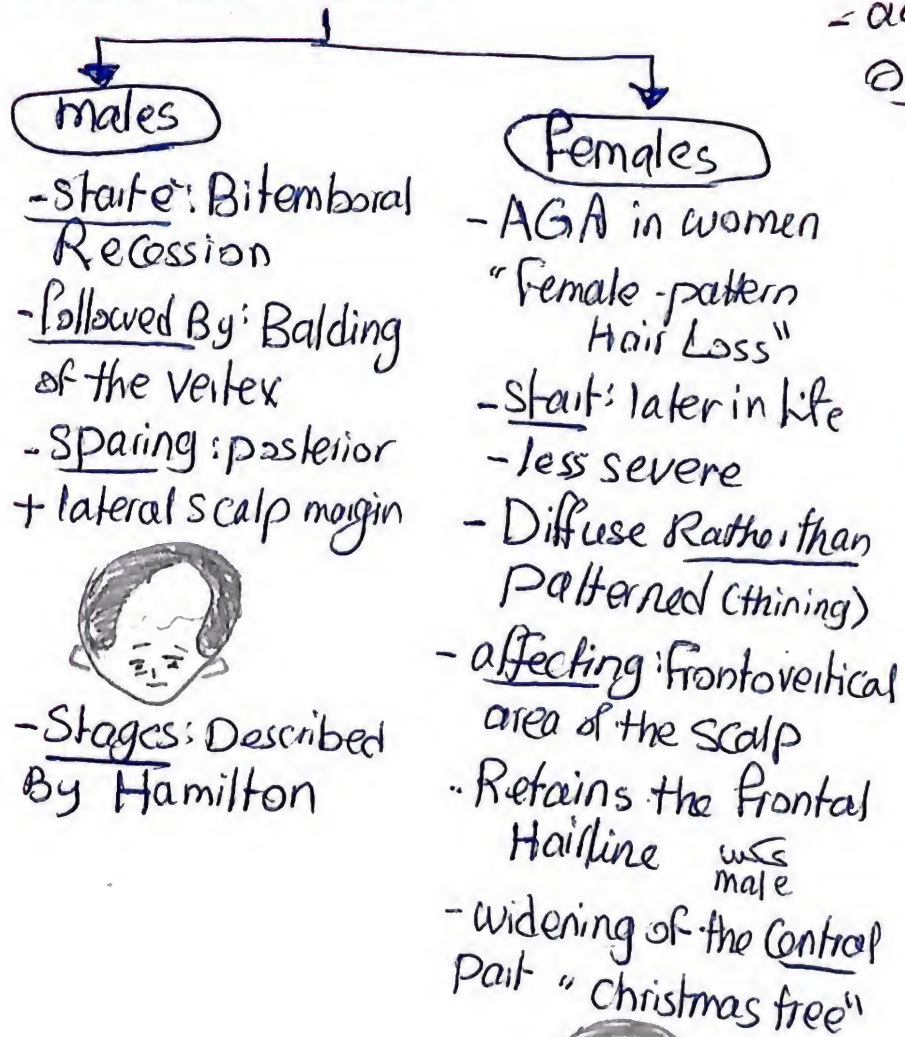

• Grading: By Ludwig classification:
- according to central part width compared to occipital width:



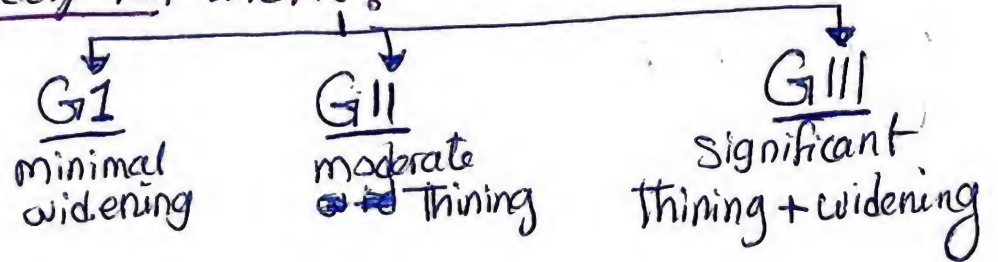

• Female Androgenic Alopecia of Male pattern "FAGA-M"

- Occur in the following
 - persistent adrenarche Syndrome
 - Adrenal - Ovarian tumoral Alopecia
 - post-hysterectomy Alopecia
 - Involution Alopecia: D.t skin atrophye Aging

• treatment:

① Systemic Antiandrogens:

→ For women as hirsutism

Finasteride:

- 1 mg/d → for male pattern hair loss
- 2.5 mg/d → female pattern hair loss
- 5 mg/d → High grade prostatic Carcinoma
- Stops Hair loss in 90% of pt for 5y
- Regrowth in 65%.
- used continuously to sustain Regrowth
- A study: 1% finasterid topically vs finasterid tablets for AGA
Show: Both have similar effect

② Topical:

1 - Minoxidil 2% Regaine

- potent vasodilator
- effective orally for hypertension
- when applied topically: 1 mL - twice daily regimen

→ 2% solution in alcohol and water Base
Containing 10% propylene glycol

- ↑ Cutaneous Blood flow to scalp
- Act as biologic response modifier.
↓
leading to: Conversion of Vellous to Terminal Hair in 30% of ptns.
- Possesses a direct effect on the dermal papillae and on hair matrix cells

→ The Best Responders are: the Youngers who had smaller (<10 cm) area of alopecia with Recent onset

→ Regression: occur after stoppage of treatment within 3 months → to the State Before itt So Application is Forever

→ minoxidil 2% → approved for: women - men

→ 5% → for men only

But Now there is Women's ROGAINE
once daily for female pattern loss 5% Aerosol

→ once daily 5% minoxidil Foam → is effective as twice daily 2% solution in ♀ w/ androgenic alopecia

2-Tretinoin:

- tretinoin enhances the trichogenic effect of minoxidil

3-Diazoxide (vasodilator)

Omexin (angiogenesis)

Topical Cyclosporin:

4-Prostaglandin analogues:

- | | |
|--|--|
| <p>↓</p> <p><u>Topical 0.1% Latanoprost</u></p> <ul style="list-style-type: none">- significant ↑ in hair density- for Both terminal and vellus hairs on the Latanoprost-treated site → when compared to Baseline | <p>↓</p> <p><u>Injection 0.3% Bimatoprost</u></p> <ul style="list-style-type: none">- Scalp injections- weekly for <u>12 wks</u>- Then biweekly for <u>4 weeks</u> |
|--|--|

5-Platelet rich plasma injection:

- simple, cost effective - feasible
- the options for androgenetic alopecia

③ Light therapy: "655 nm / red light"

"Laser Comb"

- hairbrush-like device
- approved to promote hair growth in males and females
- Effect: ↑ vascular circulation - ATP production
So enhancing Matrix cell proliferation.

④ Cosmetic surgeries:

- Hair transplantation
- Scalp reduction

⑤ Cosmetic methods:

- wigs - hair pins
- Camouflage (tinted powder-spray)
- Toppik (Keratin Based fibers adhere to scalp + existing hair)

☀ Post-operative pressure-induced Alopecia: ☹

- 1- lengthy surgical operation (prolonged contact of operating table)
- 2- Sustained blunt Trauma to scalp

☼ Trichotillomania ☼

- D.F: psychological Disorder →

in which the individual have habit of twisting the hair around his finger and pulling a bunch of hairs out.

- more in females (5:1), children

- ptn → Deny plucking hair

- History → emotional stress

- Clinically:

• ill - defined patch in one frontoparietal Region → on which → Hairs are twisted and Broken at various distances from the Clinically normal scalp.

• other less common sites:

↳ eye brows ↳ eyelashes
↳ pubic area.

- Trichophagy: - Chewing and swallowing of the hair that pulled out
→ intestinal obstruction

- Pathogenesis:

- it's grouped under: Impulse control disorders
not elsewhere classified causing clinically
significant stress or impairment

- DSM-IV diagnostic Criteria for trichotillomania:

1 - Recurrent pulling out of one's hair → noticeable
Hair Loss

2 - ↑ Sense of tension immediately Before pulling
out the hair — or when attempt to resist Behavior

3 - Pleasure - gratification - relief → when pulling

4 - it's Not mental disorder or Not Due to
general medical Condition

5 - Clinically: marked distress or impairment
in: Occupational - Social - or other areas of
functioning

- The problem may be:

1. mild habit 2. Impulse Control disorder

3. personality disorders 4. Body dysmorphic
Disorder

- Lab evaluation: Not Required.

- Trichogram:

In the affected area -

- ↓ ↓ number of telogen hairs
- 2ry trichodystrophies & fractured Distal ends

In the unaffected area: Normal

- Hair growth window:

- Steady ↑↑ in hair density → noted in shaved area.

- Histopathology:

- Distorted follicular anatomy (in absence of inflammation)
- Multiple Catagen Follicles
- perifollicular Hemorrhage
- Pigment Casts and Keratin plugs "Trichomalacia"

- Differential Diagnosis:



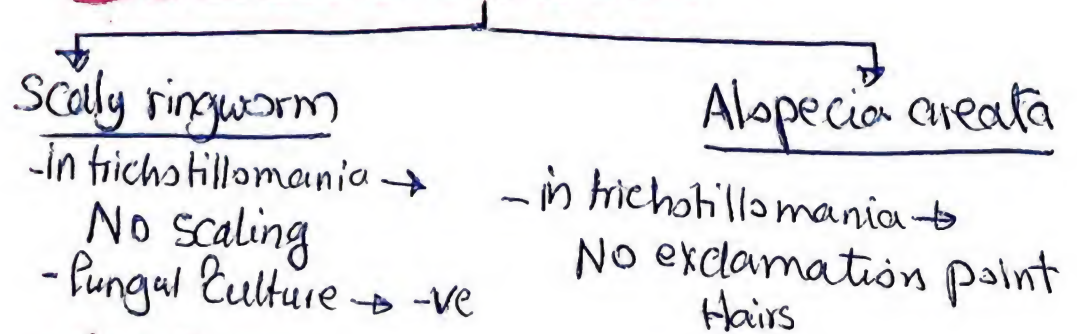

- treatment:

- Psychiatric Counseling
- with minor - or - major - tranquilizer
- N-acetylcysteine → glutamate modulator
- Can be effective in Reducing symptoms.
- it act By: Restoring the extracellular glutamate Concentration in the nucleus accumbens → ↓↓ its level which is Responsible for: Pathogenesis of Compulsive behaviors.

❖ Temporal triangular Alopecia ❖

- congenital - appear at Birth.
- non scarring triangular shaped alopecic patch.
- temporal scalp

Alopecia areata

- D.F.: Common skin disorder
- affect Both sexes-

• Etiology:

① Genetic Factors:

1. Family History in 20%.
2. associated & Congenital Diseases
 - ↳ Down syndrome
 - ↳ Vogt - Koyanagi syndrome.
 - ↳ atopy
3. HLA - DQ7, DQ3, DR11 → susceptibility HLA markers for all forms of AA.
- HLA DR4 & DQ7 → marker for severe longstanding alopecia totalis / universalis

② Immunological Factors:

- autoimmune Disease (melanocytes associated antigens)

- Autoimmunity → supported by the association with autoimmune Diseases:

- LE - vitiligo - pernicious anemia
- Thyroid diseases

- The presence of Autoantibodies in some diseases

↳ Thyroid autoantibodies

- Presence of lymphocytic infiltrate (T-helper) in and around hair follicles & LCs in bulbar region

- Peripheral Blood → ↓↓ Circulating T-suppressor cells with normal T-helper cells

③ Emotional stress:

④ Hormonal Fluctuation, infectious Agents, Vaccinations

⑤ Deficient of Vitamin D:- recently found in pts & AA & inverse correlation & Disease severity

⑥ ↑↑ Bilipid peroxidation & defective superoxide dismutase activity found in AA

• Hair follicle growth cycling modulation in AA:

- **Exogen** → is the controlled shedding of club hair fibers.
- in healthy individuals → shedding normally occur During anagen growth Phase → as new hair fibers produced
- In the Development of Alopecias → exogen occurs in advance of renewed anagen growth → leaving a hair follicle devoid of visible hair fibers "State called **"Kenogen"**"

• Forms of disruption of the Hair growth Cycle in AA:

- 1- Anagen phase become inflamed and maintained in dystrophic Anagen state → unable to produce hair fibers of significant size or integrity

2 - Hair follicles → forced into telogen phase → then cycle through multiple Anagen-telogen Phases of brief Duration

3 - When AA is **Chronic** → The hair follicles tend to persist in prolonged telogen phase without an apparent attempt to Return to an anagen growth phase

• Hypothesis for AA development

- Normal Anagen hair follicle KCs lack MHC I-II → so they are immunologically privileged
- Hair follicle immunoprotection is transient → limited to anagen growth cycle stage.
- Regression of the hair follicle in Catagen → involves:
 - Significant apoptosis
 - Immune cell infiltration
- This Normal hair follicle cycling event → continuously expose the immune system to Low levels of hair follicle derived antigens leading to → autoimmune Reaction

• Histopathology:

- ch.ch: presence of miniature hair structures of Early Anagen or telogen
- peribulbar lymphocytic infiltrate → "Swarm of bees"
- Seen mainly of T-helper type with CD4/CD8 ratio → Higher in clinically active disease.
- ch.ch the Acute phase of AA.
- According to the Disease Stage:



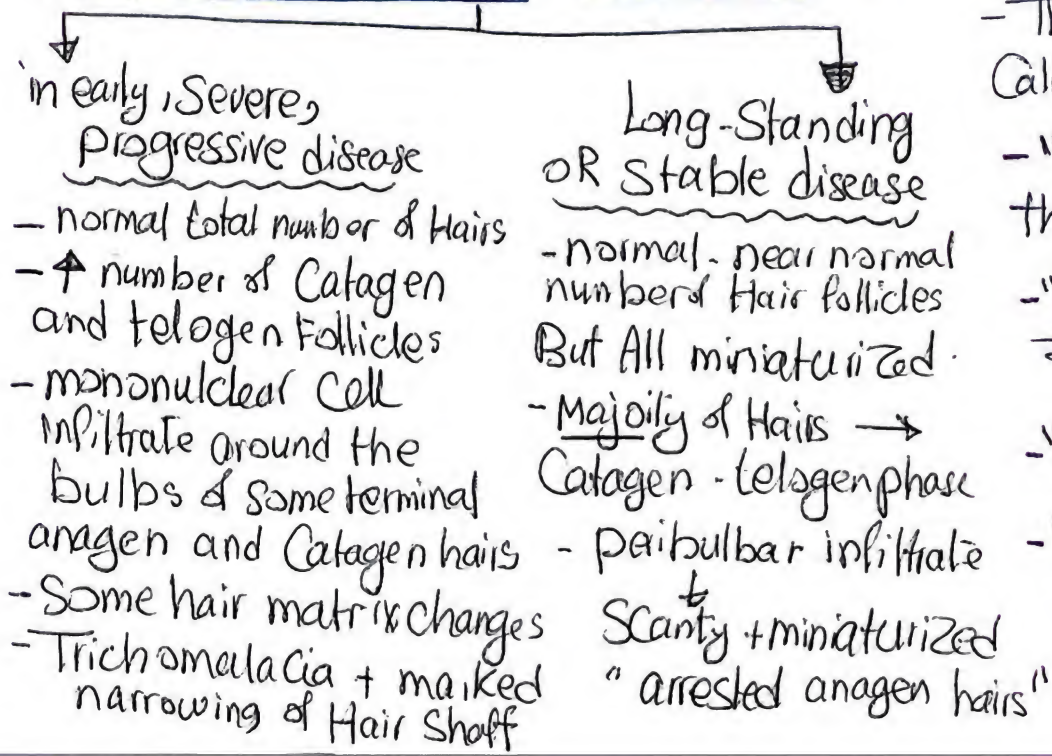

• Clinical features:

- Sudden . Complete loss of Hair in Circumscribed area → in which Skin is Totally normal
- "Exclamation-mark hairs":
 - Thin proximally - thick distally → Can be easily pulled out
 - may present around the patch of AA → indicating: progression of the patch.
- Regrowth at first line & un-pigmented
- The hair gradually resume their normal Caliber and color.
- "Ophiasis" Extension of AA along the Scalp margin → which is progressive
- "Alopecia totalis":
 - Total Loss of Scalp hair
- "Alopecia Universalis" Total Loss of All Body hair
- "Reticular variant":
 - Recurrent Patchy Disease, Hair loss in one area and spontaneous regrowth in other area.

"Alopecia areata incognita" Diffuse

- Rare form of AA
- Predominantly in young women
- The typical patchy distribution of Hair Loss of classic AA → Absent
- Abrupt + Intense hair Loss → ch.ch
- clinical picture → Resembles that of telogen effluvium

"Acute Diffuse and total Alopecia"

- new variant of AA
- Rapid progression and extensive involvement
- Alonge: favorable prognosis
- Can be misdiagnosed as telogen effluvium

Site:

Scalp = commonest, Beard, Moustache.

Trichogram:

- normal telogen hair root pattern
- if progression is rapid → it is Telogen dystrophic

Association:

- ① Atopy: affect the prognosis
- ② Nail changes:
20% . pits . Longitudinal ridging . Thickening the intensity of which parallels that of Hair loss
- ③ Eye changes: Cataract in alopecia-Otalis

Course and prognosis:

- Variable and Unpredictable.
- The Duration & initial attack → < 6 months in 33% of ptn, < 1 yr in 50% of ptn.
- 33% of ptn → never Recover.
- The incidence of Relapse 85%
- The Extent of AA involvement → is the most important prognostic factor

Bad prognostic sign:

- | | |
|----------------------------------|---------------------------|
| 1. AA è Atopy | 5. Affection of Eye Brows |
| 2. Ophiasis | |
| 3. Multiple lesions | 6. Nail changes |
| 4. presence of exclamation marks | |

• treatment:

(A) Topical therapy:

[1] Topical or intraCutaneous injections of Steroids

Topical

- Topical midpotent Corticosteroid
- 1st choice in children
- 0.05% clobetasol propionate ointment under occlusion.
- in alopecia totalis
- alopecia Universalis

intralesional

- By dermojet
- e.g. Triamcinolone suspension
- may produce complete hair regrowth
- 5 mg/ml → to Scalp
- 2.5 mg/ml → to Face.
- every 4-6 weeks
- stop if No improve after 6 months

[2] Non-specific irritants:

- Anthralin 0.5% to 1% short contact therapy → equals parts of
- tincture iodine
- Tr. Capsicum
- Tr. Cantharides

[35]

[3] Topical immunotherapy: e.g. dinitro-chloro-benzene (DNCB)

OR di-phenylpicrylhydrazyl (DPPH)

alternative in pt who doesn't develop allergic reaction to DPPH.

→ stop if No improve after 6 months

[4] phototherapy: (PUVA), Excimer laser

Infrared irradiation, Fractional photothermolysis

[5] Minoxidil 2-5% solution

[6] Topical Cyclosporine:

[7] Capsaicin

[9] Bexarotene:

[8] Prostaglandin analogues

↓
Latanoprost
Bimatoprost 0.03%

[10] Topical Calcineurin inhibitors: tacrolimus

[11] Platelet Rich plasma:

→ PRP ↑↑ hair regrowth significantly
→ ↓↓ hair Dystrophy, Burning, Itching sensation

Better compared to TrA (Triamcinolone acetonide)

(DRP): it's a preparation taken from pt's own Blood in which platelets are enriched in concentrated plasma, platelets which coagulate wounds

- Platelets when activated → Secrete Cytokines, growth factors
- in Hair → Stimulate human dermal papilla cells.
→ ↑ Survival of hair follicle cells (antiapoptotic effect)

B Systemic therapy:

- systemic steroids → the only disease arresting treatment via arresting the underlying inflammatory process.
- its use is reserved for the Rapid onset or rapidly progressive extensive active AA
- Oral prednisolone → 0.5 - 0.8 mg/kg slowly tapered over 2 months not exceeding 3 months
- Pulsed systemic corticosteroids:
(pulsed oral or i.v.)
 - pulsed oral prednisolone 5 mg/kg/mth for 3 mths
 - pulsed i.v methylprednisolone.
 Risk of: hypokalemia - Cardiac arrhythmia
→ Careful ptn monitoring
- Systemic Cyclosporine:
- Methotrexate i.e. Low Dose prednisone → Success in the AT - AU
- Biologics: etanercept - adalimumab
Infliximab → failed



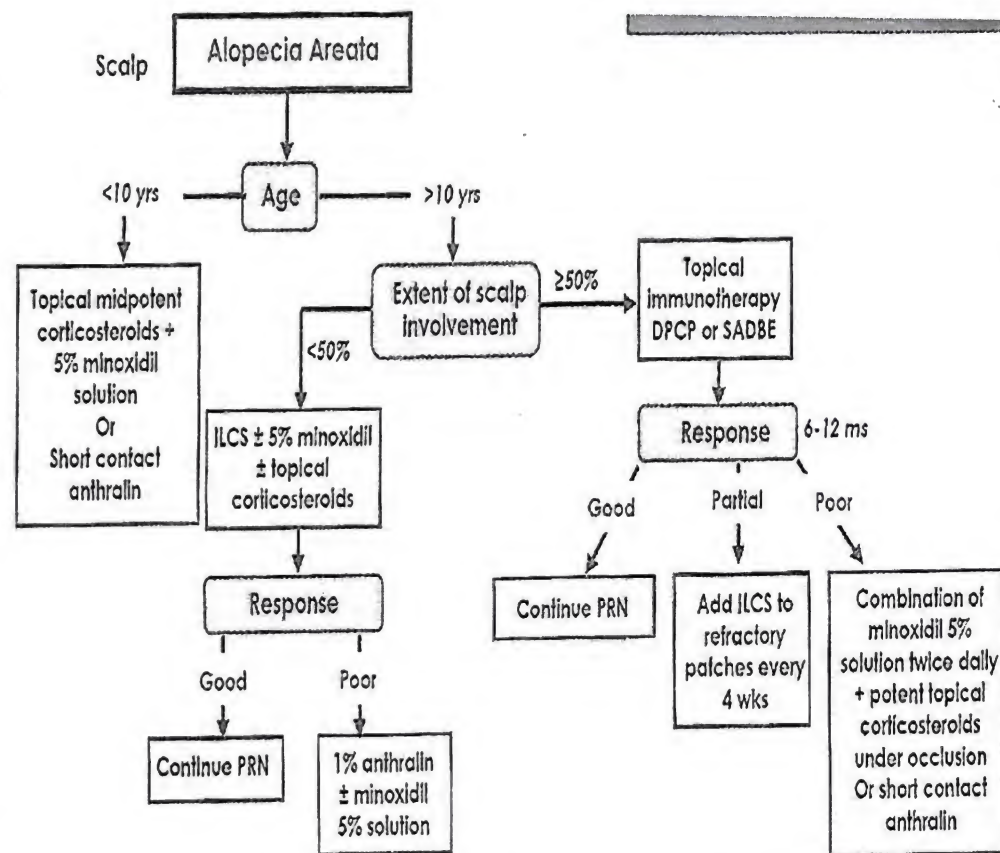

Treatment algorithm for alopecia areata involving the scalp.

❖ Alopecia in LE ❖

• Chronic DLE:

- ↳ Cicatricial alopecia & histopath. and DIF → suggest DLE
- ↳ pseudopelade Type.

• Acute SLE:

- lab test of SLE → +ve



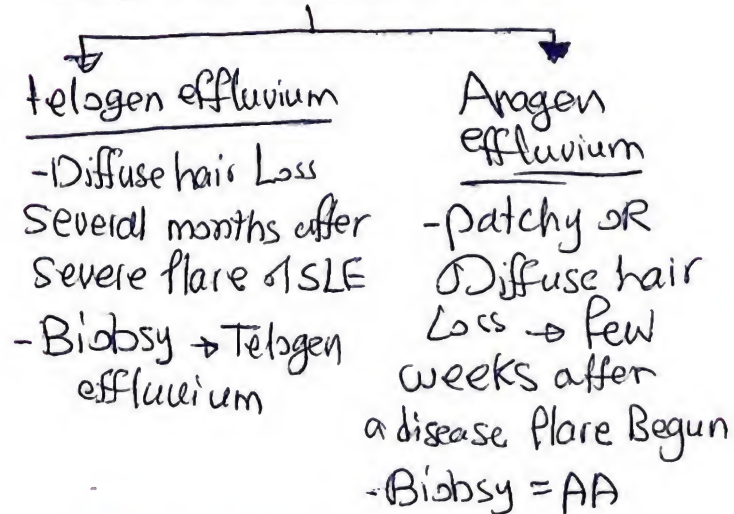

❖ Syphilitic alopecia ❖

• Two Types:

- 1- Symptomatic: e' lesions of 2ry syphilis on scalp or elsewhere
- 2- Essential: sign of latent syphilis and other cut. lesion → absent

• Examination:

- Diffuse or patchy (moth-eaten) - Non Scarring non-inflammatory alopecia
- moth eaten Alopecia → can also occur in AA, SLE

• Investigations:

- ↳ Serological test for syphilis
- ↳ Histopathology → 3 patterns
 - 1- features of 2ry syphilis e' papulosquamous lesions
 - 2- features of telogen effluvium.
 - 3- features of AA
- ↳ Hair-pull test → ↑ No. of telogen hairs
- ↳ Hair-pluck test → ↑ telogen count

❖ Drug induced associated Alopecia ❖

- Diffuse - non-Scarring - reversible alopecia
- most commonly involving Scalp

• Mechanism:

1) Direct effect on the follicle through:

[a] Interruption of anagen growth (anagen effluvium)

- common complication of Cancer Chemotherapy
- Sudden occur within Days - weeks of Drug administration

- it's severe - affecting most of scalp hair
- The high mitotic activity of Hair Follicle cells → make them profoundly susceptible to Cytotoxic agents

[B] Premature precipitation of telogen

[C] Androgenic induction:

- of normal terminal hairs to vellus hair in genetically predisposed individuals.
- e.g. androgenic progesterone.
- exogenous androgens
- anabolic Steroids

II) Indirect effects i.e. Drug-induced Systemic Disorders:

e.g. lichenoid eruption complicated by Cicatricial alopecia or Toxic Epidermal necrolysis

• Drugs Cause Anagen effluvium:

- ↳ Anti Cancer agents :- Bleomycin - Cyclosporine
- ↳ Doxorubicin - Hydroxyurea - MTX
- ↳ Colchicine :-

• Cancer Can Cause 2 Forms of Hair Loss

1. Telogen effluvium: D.t metabolic, emotional stress - & severe debilitating illness
2. Anagen effluvium: D.t chemotherapy or Radiotherapy, occur within weeks of start

DD of Dermatoses of Scalp

I) Hairly Scalp (no hair loss)

↳ (a) non-erythematous papules - plaques :-

1. Since Birth → organoid nevus
2. after puberty → pilar cysts
↳ intradermal nevus

3. After 40 yrs → Seborrheic keratosis

↳ (b) pustules, crusts & exudation

1. Contact dermatitis → scalp-neck, forehead
2. Pediculosis → Scalp
3. Keroin → Localized Boggly swelling in children
4. Acne keloid → nape of neck
- Acne necrotica

↳ (c) Itching - Scaling & oozing Erythema
Pediculosis - psoriasis - Seb. Dermatitis

II) Hair loss

↳ (a) non-Cicatricial

- Congenital
- Acquired:
 - ↳ Diffuse
 - ↳ Circumscribed

↳ (b) Cicatricial

❖ Abnormalities of Hair shaft: ❖

❑ Fracture of Hair shaft:

transverse
Oblique
Longitudinal

Trichorrhexis Nodosa TN

- Small beaded swelling along the hair shaft → transverse fracture
- Congenital - acquired from Physical Damage:
 - ↳ shampoo, dyes



- Clinically: hypotrichosis
Alopecia

- Hair fails to achieve any length.

* Congenital: seen in • menkes disease.

- trichothio-dystrophy
- arginosuccinic aciduria.
- Netherton's Syndrome

* acquired: 3 Types:-

- Proximal in Blacks
- Distal in whites
- Localized in patches of trichotillomania & Lichen Simplex

Trichoschisis

- transverse fracture across the hair shaft through the Cuticle and Cortex.
- may seen in: trichothiodystrophy



Trichoclasia

- Common "green-stick" fracture of Hair shaft.
- Consist of Transverse fracture of shaft
- Splinted partly or wholly by intact Cuticle



Trichoptilosis

- Longitudinal splitting of distal end of the hair "split ends"



→ Brittle, sulfur-deficient hair & thyosis
↳ part of IBIDS Syndrome: Brittle hair

Intellectual impairment
Decrease fertility
Short stature

- Trichorrhexis invaginata

- Bambo-hair
- nodal swelling of hair shaft
- Invagination of distal hair into the proximal portion → producing "Ball + glove" deformity
- Its Due to: Defect in keratinization within the cortex and internal Root sheath
- associated e.g. lethyosis linearis Circumflexa and atrophy in **Netherton's Syndrome**



- pili bifurcati "pili multigemini

- Two hairs in same follicle → bifurcate
Then rejoin, each branch has its own cuticle

- pili annulati

- Alternating bright and dark Bands seen in hair shaft e.g. reflected light.
- Light Bands Dit abnormal air-filled Cavities with ↑ light reflex
- Sporadic or Familial
- normal hair Length.

- Monilethrix "beading of hair"

- elliptic nodes → separated By narrower internodes → non medullated
- Longitudinal grooves over the internodes
- appear in early childhood with brittle
- Beaded hairs → emerge From keratotic, follicular papules
- the hair fracture easily → alopecia Can be Severe
- point mutation → Found in the hair Cortex Specific Keratin genes **KRT86 - KRT81**
- Mutations Found in the genes That encode



- pseudomonilethrix

- the hair shaft → irregular flattened
→ expanded areas.
- The Cuticle is intact over the nodes and internodes




Bubble Hair

- The involved hair → is straighter and stiffer than normal.
- By light microscopy → The hair shafts → contain large - irregularly spaced "bubbles" → that expand and thin the hair cortex.
- Hair fractures occur at the site of large bubble.

UNCombable hair Syndrome

- pili trianguli et Canaliculi
- "Spun glass Hair"

- The hair shaft → triangular in Cross Section 
Longitudinal grooves
- Represent → diffuse form of straight hair nevus.
- The hair normal in quantity Blond Dry • Frizzy, Hard, rough to the Touch • Can't be Brushed or Combed

- Abnormal Keratinization of the → internal Root Sheath is postulated to Cause the irregularly Shaped Hair shafts :-
 - "Triangular shape on cross section"
 - Longitudinal groove → Best seen o' Scanning electron microscopy
 - possible improvement o' biotin

Plica neuropathica

- uncommon acquired Condition in which groups of hair are matted together to form a malodours, impenetrable, irreversible mass
- Pediculosis Capitis • Scalp inflammation.

- PF! • Kinky Hair • Febrile illness
- Frequent used harsh shampoos
- Psychological disturbances D.t hair neglect
- Poor hygiene → severe infestations e. Resultant → exudates → matting hair

III Hair Shaft coiling + twisting:

Pili Torti

- Hair Shaft → flattened + twisted through 180° around their long axis
- 4, 5 twists → at irregular intervals along the hair shaft → spangled or beaded appearance.
- The involved hairs: Brittle - Break off easily - Don't achieve normal hair length.
- associated e':
 - Hypohidrotic ectodermal dysplasia
 - Menke's Syndrome
 - Bazex Syndrome
 - Cebcc - follicular atrophodema)
 - Bjornstad's Syndrome
 - Crandall Syndrome
 - Netherton's Syndrome

Woolly Hair



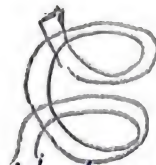

- tightly coiled hair in individuals of non-Negroid
- It's normal in most Blacks

4 Clinical Types:

- 1 Hereditary dominant woolly hair
- 2 Familial Recessive woolly hair
- 3 Woolly hair nevus: At Birth, Not genetically determined
- 4 Whisker hair: - Short, Curly, Dark hair that grows around the ears in young men

Loose anagen hair Syndrome

- Young - girl e' fairly short Blond Hair That seldom needs cutting and who has Diffuse or patchy Alopecia without ↑↑ in hair fragility
- Hair-shaft → twists grooves, Angular in Cross Section
- Microscope → ruffled proximal cuticle absence of Root sheath, bent matrix

- Familial Cases → Reported
- The defect Result of → Faulty Cornification of the inner root sheath
 ↓
 it will interfere e' normal interdigitation of the inner root sheath cuticle with the hair cuticle → poor anchoring
- improvement → e' age
- DD → telogen effluvium, AA
 ↓
 Trichotillomania

IV Extraneous matter on hair shaft:

- Fungi → Tinea Capitis, Piedra
- Bacteria → Trichomycosis axillaris
- pediculosis : Nits
- peripilar Cysts → pseudonits
- Deposits → Lacquer, paint glue,



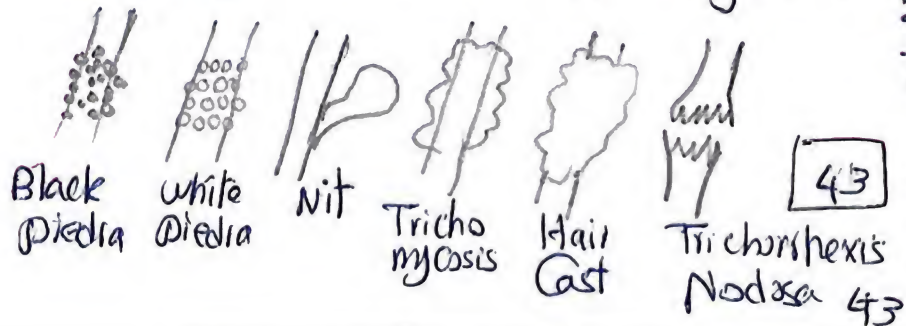

* Hair Cast:

Cylindrical Rings OR Keratin → more freely along Hair shaft, Differentiate from nits
 ↓ Don't freely slide off.

* changes in color:

- chemical structure of melanin, the number size & shape of melanin granules
- Congenital: OR D.t exogenous OR endogenous factors

1- Heterochromia: (various colors in same individual) patchy differences of hair color D.t:

- Dark hair growing from pigmented nevus
- Autosomal Dominant heterochromia
- Somatic mosaicism
- White forelock of piebaldism
- Flag → sign of kwashiorkor
- Exogenous heterochromia

2- Albinism:

3- Poliosis: Localized patch of white hair D.t lack of melanin - seen e' vitiligo - piebaldism, Waardenburg Syndrome

4- Canities: Diffuse graying - whitening of Hair over time D.t progressive Reduction in melanocyte

• androgen dependant Dermatoses:

- Hirsutism
- AV
- AGA
- Seb. Dermatitis
- Fox Fordyce
- Becker's melanosis
- Hidradenitis suppurat

• Causes of Hair loss

A) Non-Cicatricial Alopecia

Congenital

- Progeria
- Ectodermal dysplasia
- Rothmund-T. S.
- Netherton S.

- Trauma
- Ringworm
- Syphilis

Acquired

① Diffused

- Telogen effluvi
- Anagen effluvi
- Androgenic Alopecia
- Drugs: anticoagulant
- ↓ Zinc
- Anemia
- Endocrine: DM

② Localized:

- androgenic alopecia
- Alopecia areata

B) Cicatricial Alopecia

↳ ① Congenital:

- Aplasia Cutis
- Darier disease
- Epidermal Nevi
- Pseudokeratosis

↳ ② Traumatic:

Trauma - Burn - Radiation

↳ ③ Infection:

Fungal: Kerion - Favus

mycobact: LV - Leprosy

Viral: HZ

Protozoa: leishmaniasis

↳ ④ Tumors:

BCC - SCC - metastasis

↳ ⑤ CT:

DLE - DM - morphea

↳ ⑥ Others:

LP - CP - PG
acne keloidalis

• Loss outer 1/3 of eye brows:

↳ Alopecia areata

- ↳ Leprosy
- ↳ Myxedema
- ↳ Trichotillomania

Hair

- Biology of hair cycle. (2009).
- Trichogram. (2009).
- Investigative procedures for a case of hirsutism. (2008).
- Management strategy of androgenetic alopecia. (2008).
- Hyperhidrosis (2005).
- Diffuse hair fall (2003).
- Anti-Androgens (2002).
- Assessment of diffuse hair falling in a 30 years old female patient (2001).
- The treatment of androgenetic alopecia (2001).
- Hair growth promoters (2000).
- Circumscribed area of loss of scalp hair: discuss how to arrive at the diagnosis of a case of (1994).
- Circumscribed area of loss of scalp hair: discuss how to arrive at the diagnosis of a case of (1994).
- Differential diagnosis of paular lesions on the genitalia (1994).
- Differential diagnosis of popular eruptions on the scrotum (1993).
- How to evaluate a case of erythroderma in an adult (1993 - 1988).
- Androgen dependent dermatosis and comment briefly on their treatment (1991).
- Cutaneous manifestations of malnutrition (1990).
- Actinic cheilitis (1989).
- Define dyskeratosis – mention four diseases in which it occurs (1988).
- Enumerate skin diseases associated with gastrointestinal polyposis – describe clinical picture of one of them (1985).
- Circumscribed area of loss of scalp hair: discuss how to arrive at the diagnosis of a case of (1994).
- Draw a cross and longitudinal sections of hair follicle (1984).
- Mention 4 causes of telogen effluvium (1984).
- Differential diagnosis of blistering lesions of the mouth (1993).
- Differential diagnosis of warty lesion on the hand (1993).
- Differential diagnosis of few hyperpigmented patches on the back (1992).
- Skin disorders associated with pregnancy (1992).
- Differential diagnosis of papulo-pustular eruptions on the face (1991).